Phase maps reveal cortical architecture

Bruce Fischl*†\$ and Lawrence L. Wald*†

*Athinoula A. Martinos Center, Department of Radiology, Massachusetts General Hospital, Harvard Medical School, Charlestown, MA 02129; †Harvard–Massachusetts Institute of Technology Division of Health Sciences and Technology, Cambridge, MA 02139; and †Massachusetts Institute of Technology Computer Science and Artificial Intelligence Laboratory, Cambridge, MA 02139

n this issue of PNAS, Duyn et al. (1) present a magnetic resonance imaging (MRI) technique that reveals astonishing and hitherto unseen details of the architecture of the cerebral cortex of living human beings. The cortex (Latin for "bark" or "outer rind") is a thin layer of gray matter that is highly folded to attain a large surface area within the limited volume of the human skull, and it is thought to be the substrate for the vast majority of the cognitive skills that we possess. That the cortex has an interesting laminar structure, and that this structure may relate to its functional properties, has been known for more than 100 years (2, 3). Directly visualizing these laminar properties in living humans is one of the central goals of structural neuroimaging research. From a neuroscience standpoint, the importance of imaging cortical architecture stems from the fact that the human cortex can be parcellated into discrete regions based on changes in the laminar distributions of cell types and density, dating back to the classic work of Korbinian Brodmann a century ago, one of a number of famous cortical parcellations (3-7). These regions, frequently referred to as "cortical areas," are strongly tied to the functional properties of the brain, and hence being able to robustly and routinely delineate them in vivo would be a fundamental tool in research aimed at deepening our understanding of the human brain.

The challenge of visualization of cortical architecture is illustrated in Fig. 1, which shows a coronal section (a plane perpendicular to the line connecting the nose to the back of the head) through the human medial temporal lobe, one of the regions affected earliest by Alzheimer's disease (AD) (8). In MRI there is a direct relationship between resolution and signal-to-noise ratio (SNR). Specifically, the SNR varies with the third power of the linear dimension of a voxel (or linearly with the volume of a voxel). Fig. 1 Left shows a standard in vivo MRI scan obtained at ≈1-mm resolution, requiring 8.5 min to acquire. Fig. 1 Center is of a portion of a fixed ex vivo brain acquired at 100-μm isotropic resolution, and Fig. 1 Right is a standard Nissl stain, which marks cell bodies as dark spots. As can be seen, the ex vivo MRI scan in the center reveals much of the same laminar information as the



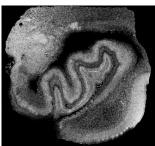

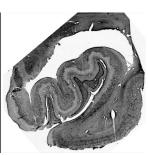

Fig. 1. Comparison of coronal sections through the medial temporal lobe *in vivo* (*Left*), *ex vivo* (*Center*), and histological images. (*Left*) Standard 1-mm *in vivo* image of a temporal lobe. (*Center*) A 100- μ m isotropic *ex vivo* MRI image showing laminar structure in the cortex and the hippocampus. (*Right*) Nissl stain revealing distribution of cell bodies into layers. Neda Bernasconi and Jean Augustinack (Harvard Medical School, Boston, MA) provided these images.

histological image on the right, again showing that MRI has the potential to probe laminar architecture. The additional SNR required to obtain Fig. 1 Center relative to Left is approximately a factor of 1,000 or the ratio of the volume of the voxels in each image. This resolution is achievable in imaging ex vivo samples because of a number of factors that result in a dramatic increase in SNR, including scan times that would be prohibitively long in vivo (e.g., >12 h), the placement of small coils in close proximity to the sample with no intervening skull, and the absence of artifacts and image blurring due to respiratory and cardiac cycles. None of these factors are applicable in vivo, implying that the SNR needed to attain the image resolution to visualize these details in vivo must be obtained elsewhere.

The fundamental technique used by Duyn et al. (1), using phase changes in the MRI signal that arise from local variations in the magnetic susceptibility of brain tissue to reveal underlying anatomical structure, has been in use for some time (8, 9). The contributions of the present paper are in bringing this technique to the level where it can be used to study the internal structure of the cortex and the simply astonishing images that they have obtained. As always in MRI, the increase in resolution comes about because of an increase in SNR, which can then be traded off for smaller voxel sizes. The authors achieve the unprecedented SNR and resolution through advances on a number of fronts. First, they worked with state-of-the-art ultra-high-field magnetic resonance equipment and solved some of the confounds associated with imaging at this type of field strength, such as the modulations in the magnetic field induced by respiratory cycles. Second, they were quick to realize that by measuring phase changes rather than signal magnitude they were severalfold more sensitive to susceptibility-based contrast, a contrast that is enhanced at higher field. Finally, they realized that the internal structure of the cortex offers an attractive target for this contrast mechanism. The result is a convincing demonstration that these images can be useful for directly visualizing the underlying laminar architecture of the cortex.

The basic insight of using the signal phase to reveal anatomical and physiological details of the human brain was developed more than a decade ago (9) and has been dubbed susceptibility weighted imaging (SWI) (8). The technique allows the visualization of phase difference in the hydrogen protons precessing at a rate that is proportional to the local magnetic field. When brain structures magnetize to different degrees, the result is local variations in the magnetic fields in and around these structures, and changes in the phase thus reflect anatomical and physiological

Author contributions: B.F. and L.L.W. wrote the paper.

See companion article on page 11796.

The authors declare no conflict of interest.

[§]To whom correspondence should be addressed at: Nuclear Magnetic Resonance Center, Massachusetts General Hospital, Harvard Medical School, Building 149, 13th Street, Charlestown, MA 02129. E-mail: fischl@nmr.mgh. harvard.edu.

^{© 2007} by The National Academy of Sciences of the USA

phenomena related to the source of the magnetization, such as the amount of iron in the tissue or blood. Originally this technique was applied to imaging of the vasculature by Haacke and colleagues (10), which resulted in significant clinical applications such as visualization of tumor neovasculature (11). More recently, it has been applied at ultra-high field by a group at Ohio State University to image brain structure with some success (12).

Several researchers have shown examples of being able to directly visualize laminar architecture both in vivo (13–16) and ex vivo (17-19), using signal magnitude. These studies have used exceedingly long scan sessions or extremely localized imaging to detect signatures of the cortical architecture, but none have been able to convincingly demonstrate the delineation of a entire cortical area in vivo. From a clinical standpoint, being able to detect the borders of cortical areas by using laminar properties would

- 1. Duyn JH, van Gelderen P, Li T-Q, de Zwart JA, Koretsky AP, Fukunaga M (2007) Proc Natl Acad Sci USA 104:11796-11801.
- 2. Vogt O (1910) J Psychol Neurol 15:221-232.
- 3. Brodmann K (1909) Vergleichende Lokalisationslehre der Großhirnrinde in ihren Prinzipien dargestellt auf Grund des Zellenbaues (J. A. Barth, Leipzig, Germany).
- 4. Vogt O (1911) J Psychol Neurol 18:107-118.
- 5. von Economo C (1929) The Cytoarchitectonics of the Human Cerebral Cortex (Oxford Univ Press, London).
- 6. Sarkissov S, Filimonoff IN, Kononova IP, Preobrazenskaja NS, Kukueva LA (1955) Atlas of the Cytoarchitectonics of the Human Cerebral Cortex (Medgiz, Moscow).
- 7. Flechsig P (1920) Anatomie des menschliches Gehirn Ruckenmark auf mielogenetische Grundlage (Thieme, Leipzig, Germany).

be a critical advance in our ability to diagnose disorders such as AD earlier in

Signal phase has advantages over signal magnitude in imaging cortical architecture.

their course. In AD specifically, the earliest stage of the disease is thought to be confined to a small number of cortical areas (20, 21). Thus, detecting changes in brain structure in early AD can be decomposed into two separate problems: (i) localizing the regions where an effect is expected, and (ii) detecting the effect. The phase imaging technique has the potential to aid in each of these ar-

- 8. Haacke E, Xu Y, Cheng Y, Reichenbach J (2004) Magn Reson Med 52:612-618.
- Yablonskiy D, Haacke E (1994) Magn Reson Med 32:749-763.
- 10. Reichenbach JR, Venkatesan R, Schillinger DJ, Kido DK, Haacke EM (1997) Radiology 204:272-
- 11. Barth M. Nöbauer-Huhmann I. Reichenbach J. Mlynarik V, Schöggl A, Matula C, Trattnig S (2003) Invest Radiol 38:409-414.
- Abduljalil AM, Schmalbrock P, Novak V, Chakeres DW (2003) J Magn Reson Imaging 18:284-290.
- Walters NB, Egan GF, Kril JJ, Kean M, Waley P, Jenkinson M, Watson JGG (2003) Proc Natl Acad Sci USA 100:2981-2986.
- Clark VP, Courchesne E, Grafe M (1992) Cerebral Cortex 2:417-424.
- 15. Barbier EL, Marrett S, Danek A, Vortmeyer A, van Gelderen P, Duyn J, Bandettini P, Grafman

eas. Early detection would be vital because therapeutic intervention will likely be effective only before widespread cell death. The contribution of Duyn et al. (1) vividly demonstrates that signal phase has such significant advantages over signal magnitude in imaging cortical architecture, thus bringing neuroimaging one step closer to the in vivo delineation of cortical regions.

This work was supported in part by the National Center for Research Resources (NCRR) (P41-RR14075, R01 RR16594-01A1), the NCRR Biomedical Informatics Research Network Morphometric Project (BIRN002, U24 RR021382), the National Institute for Biomedical Imaging and Bioengineering (R01 EB001550), the National Institute for Neurological Disorders and Stroke (R01 NS052585-01), and the Mental Illness and Neuroscience Discovery (MIND) Institute, and is part of the National Alliance for Medical Image Computing (NAMIC), funded by the National Institutes of Health (NIH) through the NIH Map for Medical Research Grant U54 EB005149.

- J, Koretsky AP (2002) Magn Reson Med 48:735-
- 16. Bridge H, Clare S, Jenkinson M, Jezzard P, Parker AJ, Matthews PM (2005) J Vis 5:93-102.
- Augustinack, JC, van der Kouwe AJW, Blackwell, ML, Salat, DH, Wiggins CJ, Frosch MP, Wiggins GC, Potthast A, Wald, LL, Fischl BR (2005) Ann Neurol 57:489-494.
- 18. Fatterpekar GM, Naidich TP, Delman BN, Aguinaldo JG, Gultekin SH, Sherwood CC, Hof PR, Drayer BP, Fayad ZA (2002) AJNR Am J Neuroradiol 23:1313-1321.
- 19. Pfefferbaum A, Sullivan E, Adalsteinsson E, Garrick T, Harper C (2004) Neuroimage 21:1585-1595.
- 20. Gomez-Isla T, Price JL, McKeel DW, Jr, Morris JC, Growdon JH, Hyman BT (1996) J Neurosci 16.4491-4500
- 21. Braak H, Braak E (1991) Acta Neuropathol (Berlin) 82:239-259.